CASE REPORT

Open Access



Peripheral retinal nonperfusion using widefield imaging with von Hippel-Lindau disease

Jose S. Pulido^{1,2*}, Lauren A. Dalvin^{1,3}, Timothy W. Olsen¹, Fukutaro Mano¹, Michael Yu³ and Carol L. Shields³

Abstract

Background: To describe a case of von Hippel-Lindau disease with peripheral retinal nonperfusion.

Case presentation: A 66-year-old female with known cerebellar and midbrain hemangioblastomas was evaluated for a retinal hemangioblastoma in the right eye. She underwent widefield fluorescein angiography, which showed hyperfluorescence localized to the hemangioblastoma surrounded by peripheral retinal nonperfusion in the same quadrant.

Conclusions: Further widefield imaging studies are required to determine if peripheral retinal nonperfusion is a common finding in von Hippel-Lindau disease.

Keywords: Eye, Tumor, Hemangioblastoma, Fluorescein angiography, Nonperfusion, von Hippel-Lindau

Background

Prior studies have shown that patients with von Hippel-Lindau (VHL) disease can develop not only retinal hemangioblastomas but also retinal neovascularization [1, 2]. The etiology of retinal neovascularization in VHL is unknown. We describe widefield fluorescein angiography features of a patient with VHL.

Case presentation

A 66-year-old female with known VHL disease was referred for ocular evaluation. Systemically, she had cerebellar and midbrain hemangioblastomas. She had prior trauma to her left eye 40 years earlier for which she had undergone evisceration. She had open-angle glaucoma in the right eye for which she was using latanoprost and timolol maleate once daily.

On presentation, visual acuity was 20/60 in the right eye with intraocular pressure of 15 mmHg. The anterior segment examination of the right eye was unremarkable. On funduscopic examination, a VHL-related retinal

*Correspondence: pulido.jose@mayo.edu

Full list of author information is available at the end of the article



hemangioblastoma was seen superotemporal to the macula associated with dilated feeding and draining vessels (Fig. 1). There was no peripheral retinal detachment, but there was intraretinal fluid extending from the hemangioblastoma towards the temporal macula seen by optical coherence tomography (Fig. 2).

Widefield fluorescein angiography was performed, which showed fluorescein uptake and leakage from the hemangioblastoma and peripheral retinal nonperfusion anterior to the tumor in the superotemporal quadrant. Treatment of the hemangioblastoma and peripheral retinal nonperfusion was recommended; but because this was her only eye, the patient preferred close observation with monitoring for progression.

Discussion and conclusions

With widefield Optos fluorescein angiography, we have demonstrated a case of retinal nonperfusion peripheral to a VHL-associated hemangioblastoma. The underlying pathophysiology of peripheral retinal nonperfusion in VHL is unknown. We hypothesize that the hemangioblastoma could be causing a vascular steal syndrome from the peripheral retina, which subsequently causes the nonperfusion.

© The Author(s) 2018. This article is distributed under the terms of the Creative Commons Attribution 4.0 International License (http://creativecommons.org/licenses/by/4.0/), which permits unrestricted use, distribution, and reproduction in any medium, provided you give appropriate credit to the original author(s) and the source, provide a link to the Creative Commons license, and indicate if changes were made. The Creative Commons Public Domain Dedication waiver (http://creativecommons.org/ publicdomain/zero/1.0/) applies to the data made available in this article, unless otherwise stated.

¹ Department of Ophthalmology, Mayo Clinic, 200 First Street, SW, Rochester, MN 55905. USA

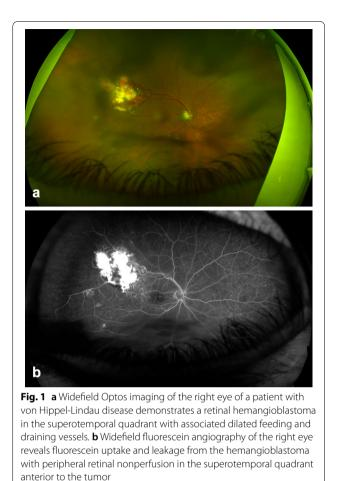

This peripheral steal phenomenon could occur in other VHL hemangioblastomas. However, we suspect that peripheral retinal nonperfusion has previously

gone unnoticed due to a lack of peripheral fluorescein

angiography imaging in these cases. This finding might help explain why we and others have seen retinal neovascularization in the past. Larger hemangioblastomas might exhibit greater steal and, therefore, cause further nonperfusion with ischemia and the development of neovascularization. Nonperfusion related to vascular steal likely begins in the retina immediately anterior to the tumor. However, nonperfusion could expand to other quadrants over time. In our patient, nonperfusion was localized to the superotemporal quadrant. Long term follow up studies would be required to assess change in area of nonperfusion over time.

VHL is caused by a tumor suppressor gene mutation. The VHL protein ubiquitinates hypoxia inducible factor-1alpha (HIF-1 α), allowing subsequent trafficking of HIF-1 α to the proteasome for breakdown of the HIF-1 α protein [3]. In the absence of HIF-1 α ubiquitination, HIF-1 α forms a heterodimer with HIF-1 β , resulting in elevated transcription of HIF target genes in all cells in the body [3]. Thus, VHL-associated hemangioblastomas have high levels of heterodimeric HIF [4]. Elevated levels of HIF cause a cascade of events, including upregulation of vascular endothelial growth factor (VEGF) [4]. Subsequent development of peripheral retinal nonperfusion in a patient with VHL likely causes further upregulation of HIF heterodimers and VEGF, which could be the impetus for retinal neovascularization. We suspect that prophylactic treatment to areas of peripheral retinal nonperfusion related to retinal hemangioblastoma could decrease levels of VEGF and prevent development of visionthreatening neovascularization.

Larger studies are needed to investigate the prevalence of peripheral retinal nonperfusion in VHL patients and to determine whether nonperfusion correlates with hemangioblastoma size and development of retinal neovascularization.

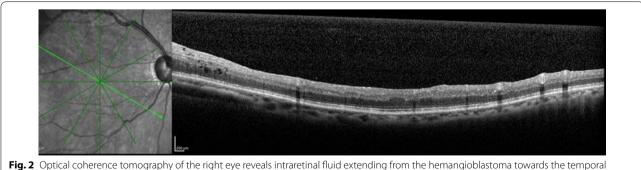

macula

Abbreviations

VHL: von Hippel-Lindau; HIF: hypoxia inducible factor; VEGF: vascular endothelial growth factor.

Authors' contributions

JSP: data collection, manuscript preparation; all other authors: critical revision of the manuscript. All authors read and approved the final manuscript.

Author details

¹ Department of Ophthalmology, Mayo Clinic, 200 First Street, SW, Rochester, MN 55905, USA. ² Department of Molecular Medicine, Mayo Clinic, 200 First Street, SW, Rochester, MN 55905, USA. ³ Ocular Oncology Service, Wills Eye Hospital, Thomas Jefferson University, 840 Walnut Street, 14th Floor, Philadelphia, PA 19107, USA.

Acknowledgements

Mrs. Denise Chase for formatting the manuscript for submission.

Competing interests

The authors declare that they have no competing interests.

Availability of data and materials

Data is contained within the patient's medical record and will not be distributed.

Consent for publication

It is a retrospective case report and, thus, consent could not be obtained, but IRB has given approval.

Ethics approval and consent to participate

IRB ruled that specific approval was not necessary for this single case report.

Funding

Support provided in part by an unrestricted grant from Research to Prevent Blindness, Inc (JSP, LAD), the Paul family (JSP), the Deshong family (JSP), the

Publisher's Note

Springer Nature remains neutral with regard to jurisdictional claims in published maps and institutional affiliations.

Received: 29 May 2018 Accepted: 21 August 2018 Published online: 03 October 2018

References

- Elborgy E, Pulido JS. Posterior pole and peripheral retinal fibrovascular proliferation in von Hippel Lindau disease. Asia Pac J Ophthalmol (Phila). 2017;6:256–60. https://doi.org/10.22608/apo.2016205.
- Chew EY. Ocular manifestations of von Hippel-Lindau disease: clinical and genetic investigations. Trans Am Ophthalmol Soc. 2005;103:495–511.
- Wang H, Shepard M, Zhang C, Dong L, Walker DT, Guedez L, et al. Deletion of the von Hippel-Lindau gene in hemangioblasts causes hemangioblastoma-like lesions in murine retina. Cancer Res. 2018. https ://doi.org/10.1158/0008-5472.can-17-1718.
- Chan CC, Vortmeyer AO, Chew EY, Green WR, Matteson DM, Shen DF, et al. VHL gene deletion and enhanced VEGF gene expression detected in the stromal cells of retinal angioma. Arch Ophthalmol. 1999;117:625–30.

Ready to submit your research? Choose BMC and benefit from:

- fast, convenient online submission
- thorough peer review by experienced researchers in your field
- rapid publication on acceptance
- support for research data, including large and complex data types
- gold Open Access which fosters wider collaboration and increased citations
- maximum visibility for your research: over 100M website views per year

At BMC, research is always in progress.

Learn more biomedcentral.com/submissions

